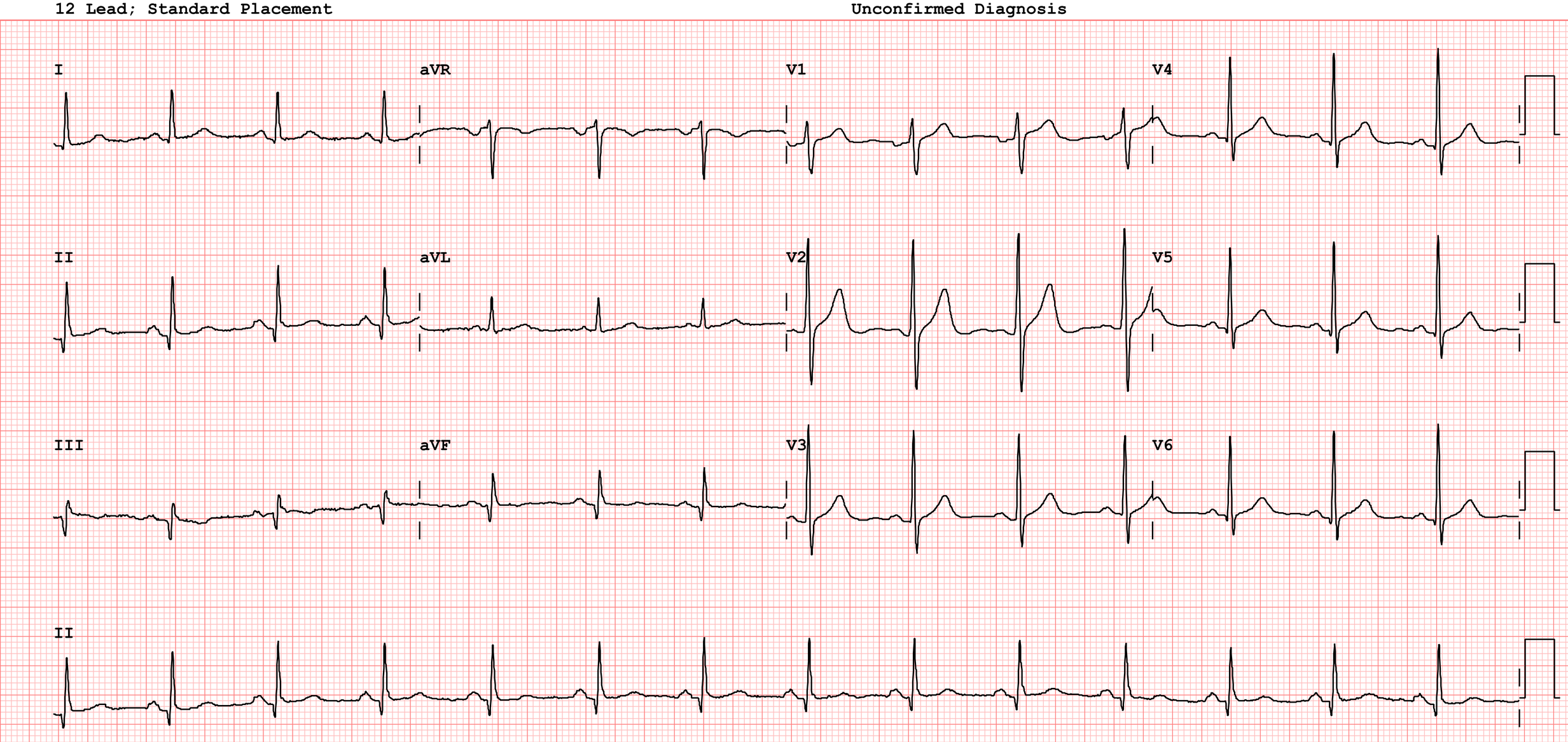
PILLALAMARRI SADANANDAM 26/10/2021 11:56:06

60 Years Male SRINIVASA HEART CENTRE,HNK,WGL.

Rate	83	. SINUS RHYTHM	normal P axis, V-rate 50- 99
RR	723	. ABNORMAL R-WAVE PROGRESSION, EARLY TRANSITION	QRS area>0 in V2
PR	141	. ABNORMAL INFERIOR Q WAVES	Qs add to 80 mS in II III aVF
QRSD	82		
QT	351		
QTcB	413		
QTcF	391		
--AXIS--			
P	41		
QRS	27		
T	16		

- BORDERLINE ECG -

12 Lead; Standard Placement Unconfirmed Diagnosis



Device: Speed: 25 mm/sec Limb: 10 mm/mV Chest: 10.0 mm/mV F 60~ 0.15-150 Hz 100B CL P?